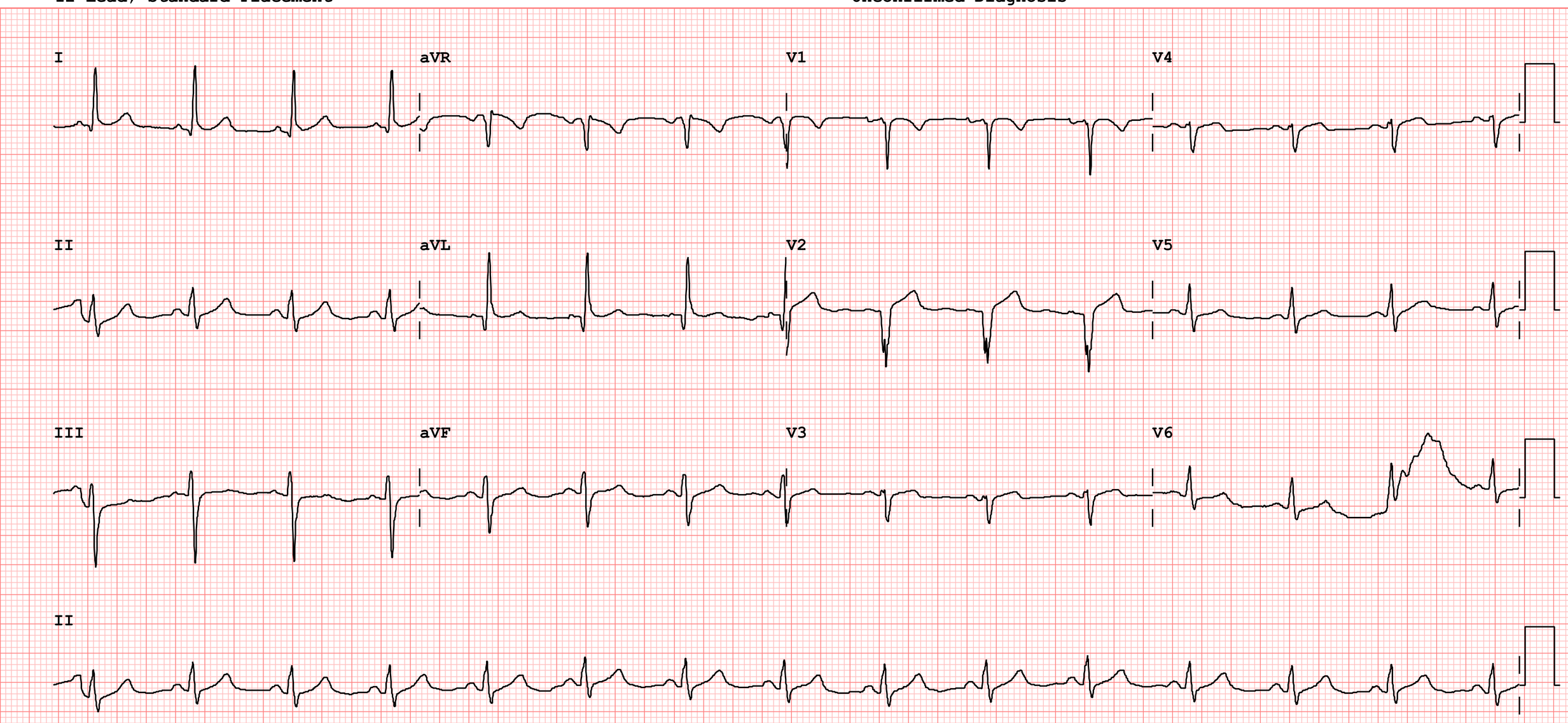
KAMPA RADHAKRISHNA 14/03/2021 10:10:37

47 Years Male SRINIVASA HEART CENTRE,HNK,WGL.

Rate	88	. SINUS RHYTHM	normal P axis, V-rate 50- 99
RR	682	. LOW VOLTAGE, PRECORDIAL LEADS	precordial leads <1.0mV
PR	128	. ANTEROSEPTAL INFARCT, OLD	Q >40mS, V1-V2
QRSD	85		
QT	326		
QTcB	395		
QTcF	370		
--AXIS--			
P	54		
QRS	-9		
T	39		

- ABNORMAL ECG -

12 Lead; Standard Placement Unconfirmed Diagnosis



Device: Speed: 25 mm/sec Limb: 10 mm/mV Chest: 10.0 mm/mV F 60~ 0.15-150 Hz 100B CL P?